## **Organ Systems Overview**

#### MATERIALS

- $\ \square$  Freshly killed or preserved rat (predissected by instructor as a demonstration; or for student dissection, one rat for every two to four students) or predissected human
- ☐ Dissection trays
- $\hfill\Box$  Twine or large dissecting pins
- □ Scissors
- □ Probes
- Forceps
- Disposable gloves
- ☐ Human torso model (dissectible)

 $\bigoplus$ 

- Name the human organ systems, and indicate the major functions of each system.
- List several major organs of each system, and identify them in a dissected rat, human cadaver or cadaver image, or dissectible human torso model.
- Name the correct organ system for each organ studied in the laboratory.

#### RE-LAB

- 1. Name the structural and functional unit of all living things. \_ The small intestine is an example of a(n) \_\_\_\_\_\_, because it is composed of two or more tissue types that perform a particular function for the body.
  - a. epithelial tissue c. organ b. muscle tissue d. organ system
- The \_ . system is responsible for maintaining homeostasis of the body via rapid communication.
- The kidneys are part of the \_
- The thin muscle that separates the thoracic and abdominal cavities is

he basic unit or building block of all living things is the **cell.** Cells fall into four different categories according to their structures and functions. Each of these corresponds to one of the four tissue types: epithelial, muscular, nervous, and connective. A tissue is a group of cells that are similar in structure and function. An **organ** is a structure composed of two or more tissue types that performs a specific function for the body. For example, the small intestine, which digests and absorbs nutrients, is made up of all four tissue types.

An organ system is a group of organs that act together to perform a particular body function. For example, the organs of the digestive system work together to break down foods and absorb the end products into the bloodstream to provide nutrients and fuel for all the body's cells. In all, there are 11 organ systems (Table 2.1). The lymphatic system also encompasses a functional system called the immune system, which is composed of an army of mobile *cells* that act to protect the body from foreign substances.

Read through this summary of the body's organ systems before beginning your rat dissection or examination of the predissected human cadaver. If a human cadaver is not available, photographs provided in this exercise (Figures 2.3 through 2.6) will serve as a partial replacement.





#### 16 Exercise 2

Table 2.1 Overv	view of Organ Systems of the Bo	ody
Organ system	Major component organs	Function
Integumentary (Skin)	Epidermal and dermal regions; cutaneous sense organs and glands	<ul> <li>Protects deeper organs from mechanical, chemical, and bacterial injury, and from drying out</li> <li>Excretes salts and urea</li> <li>Aids in regulation of body temperature</li> <li>Produces vitamin D</li> </ul>
Skeletal	Bones, cartilages, tendons, ligaments, and joints	<ul> <li>Supports the body and protects internal organs</li> <li>Provides levers for muscular action</li> <li>Cavities provide a site for blood cell formation</li> </ul>
Muscular	Muscles attached to the skeleton	<ul> <li>Primary function is to contract or shorten; in doing so, skeletal muscles allow locomotion (running, walking, etc.), grasping and manipulation of the environment, and facial expression</li> <li>Generates heat</li> </ul>
Nervous	Brain, spinal cord, nerves, and sensory receptors	<ul> <li>Allows body to detect changes in its internal and external environment and to respond to such information by activating appropriate muscles or glands</li> <li>Helps maintain homeostasis of the body via rapid communication</li> </ul>
Endocrine	Pituitary, thymus, thyroid, parathyroid, adrenal, and pineal glands; ovaries, testes, and pancreas	<ul> <li>Helps maintain body homeostasis, promotes growth and development; produces chemical messengers called hormones that travel in the blood to exert their effect(s) on various target organs of the body</li> </ul>
Cardiovascular	Heart, blood vessels, and blood	<ul> <li>Primarily a transport system that carries blood containing oxygen, carbon dioxide, nutrients, wastes, ions, hormones, and other substances to and from the tissue cells where exchanges are made; blood is propelled through the blood vessels by the pumping action of the heart</li> <li>Antibodies and other protein molecules in the blood protect the body</li> </ul>
Lymphatic/immune	Lymphatic vessels, lymph nodes, spleen, thymus, tonsils, and scattered collection of lymphoid tissue	<ul> <li>Picks up fluid leaked from the blood vessels and returns it to the blood</li> <li>Cleanses blood of pathogens and other debris</li> <li>Houses lymphocytes that act via the immune response to protect the body from foreign substances</li> </ul>
Respiratory	Nasal passages, pharynx, larynx, trachea, bronchi, and lungs	<ul> <li>Keeps the blood continuously supplied with oxygen while removing carbon dioxide</li> <li>Contributes to the acid-base balance of the blood via its carbonic acid-bicarbonate buffer system</li> </ul>
Digestive	Oral cavity, esophagus, stomach, small and large intestines, and accessory structures including teeth, salivary glands, liver, and pancreas	<ul> <li>Breaks down ingested foods to minute particles, which can be absorbed into the blood for delivery to the body cells</li> <li>Undigested residue removed from the body as feces</li> </ul>
Urinary	Kidneys, ureters, bladder, and urethra	<ul> <li>Rids the body of nitrogen-containing wastes, including urea, uric acid, and ammonia, which result from the breakdown of proteins and nucleic acids</li> <li>Maintains water, electrolyte, and acid-base balance of blood</li> </ul>
Reproductive	Male: testes, prostate, scrotum, penis, and duct system, which carries sperm to the body exterior	Provides germ cells called sperm for producing offspring
	Female: ovaries, uterine tubes, uterus, mammary glands, and vagina	<ul> <li>Provides germ cells called eggs; the female uterus houses the developing fetus until birth; mammary glands provide nutrition for the infant</li> </ul>



Many of the external and internal structures of the rat are quite similar in structure and function to those of the human, so a study of the gross anatomy of the rat should help you understand our own physical structure. The following instructions include directions for dissecting and observing a rat. In addition, instructions for observing organs (Activity 4, "Examining the Ventral Body Cavity," page 18) also apply to superficial observations of a previously dissected human cadaver. The general instructions for observing external structures also apply to human cadaver observations. The photographs (Figures 2.3 through 2.6) will provide visual aids.







Note that four of the organ systems listed in the table (Table 2.1) (integumentary, skeletal, muscular, and nervous) will not be studied at this time because they require microscopic study or more detailed dissection. ■

#### ACTIVITY 1

#### **Observing External Structures**

1. If your instructor has provided a predissected rat, go to the demonstration area to make your observations. Alternatively, if you and/or members of your group will be dissecting the specimen, obtain a preserved or freshly killed rat, a dissecting tray, dissecting pins or twine, scissors, probe, forceps, and disposable gloves. Bring these items to your laboratory bench.

If a predissected human cadaver is available, obtain a probe, forceps, and disposable gloves before going to the demonstration area.

2. Don the gloves before beginning your observations. This precaution is particularly important when handling freshly killed animals, which may harbor internal parasites.

3. Observe the major divisions of the body—head, trunk, and extremities. If you are examining a rat, compare these divisions to those of humans.

#### ACTIVITY 2

#### **Examining the Oral Cavity**

Examine the structures of the oral cavity. Identify the teeth and tongue. Observe the extent of the hard palate (the portion underlain by bone) and the soft palate (immediately posterior to the hard palate, with no bony support). Notice that the posterior end of the oral cavity leads into the throat,

or pharynx, a passageway used by both the digestive and respiratory systems.

#### ACTIVITY 3

#### **Opening the Ventral Body Cavity**

1. Pin the animal to the wax of the dissecting tray by placing its dorsal side down and securing its extremities to the wax with large dissecting pins (Figure 2.1a).

If the dissecting tray is not waxed, you will need to secure the animal with twine as follows. (Some may prefer this method in any case.) Obtain the roll of twine. Make a loop knot around one upper limb, pass the twine under the tray, and secure the opposing limb. Repeat for the lower extremities.

- 2. Lift the abdominal skin with a forceps, and cut through it with the scissors (Figure 2.1b). Close the scissor blades, and insert them flat under the cut skin. Moving in a cephalad direction, open and close the blades to loosen the skin from the underlying connective tissue and muscle. Now cut the skin along the body midline, from the pubic region to the lower jaw (Figure 2.1c, page 18). Finally, make a lateral cut about halfway down the ventral surface of each limb. Complete the job of freeing the skin with the scissor tips, and pin the flaps to the tray (Figure 2.1d). The underlying tissue that is now exposed is the skeletal musculature of the body wall and limbs. It allows voluntary body movement. Notice that the muscles are packaged in sheets of pearly white connective tissue (fascia), which protect the muscles and bind them together.
- 3. Carefully cut through the muscles of the abdominal wall in the pubic region, avoiding the underlying organs. Remember, to *dissect* means "to separate"—not mutilate! Now, hold and lift the muscle layer with a forceps and cut through the muscle layer from the pubic region to the bottom of the rib cage. Make two lateral cuts at the base of the rib

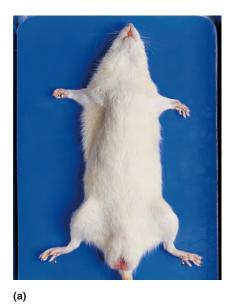

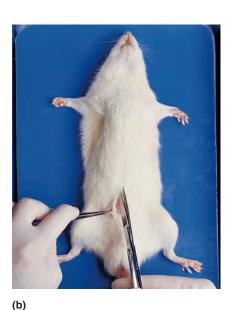

**Figure 2.1** Rat dissection: Securing for dissection and the initial incision. (a) Securing the rat to the dissection tray with dissecting pins. (b) Using scissors to make the incision on the median line of the abdominal region.







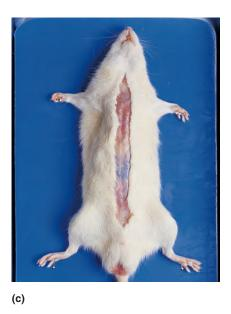

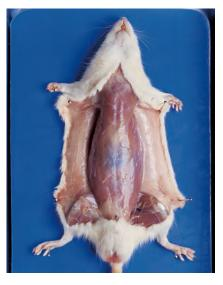

(d)

**Figure 2.1** (continued) **Rat dissection: Securing for dissection and the initial incision.** (c) Completed incision from the pelvic region to the lower jaw. (d) Reflection (folding back) of the skin to expose the underlying muscles.

cage (Figure 2.2). A thin membrane attached to the inferior boundary of the rib cage should be obvious; this is the diaphragm, which separates the thoracic and abdominal cavities. Cut the diaphragm where it attaches to the ventral ribs to loosen the rib cage. Cut through the rib cage on either side. You can now lift the ribs to view the contents of the thoracic cavity. Cut across the flap at the level of the neck, and remove it.

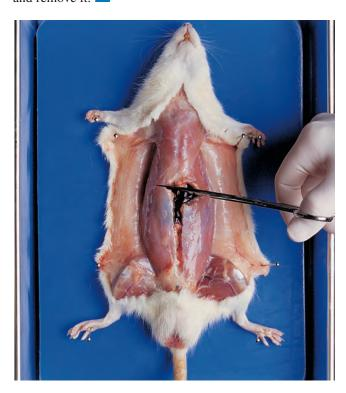

**Figure 2.2 Rat dissection:** Making lateral cuts at the base of the rib cage.

#### ACTIVITY 4

#### **Examining the Ventral Body Cavity**

1. Starting with the most superficial structures and working deeper, examine the structures of the thoracic cavity. (Refer to **Figure 2.3** as you work.) Choose the appropriate view depending on whether you are examining a rat (a) or a human cadaver (b).

**Thymus:** An irregular mass of glandular tissue overlying the heart (not illustrated in the human cadaver photograph).

With the probe, push the thymus to the side to view the heart.

**Heart:** Medial oval structure enclosed within the pericardium (serous membrane sac).

Lungs: Lateral to the heart on either side.

Now observe the throat region to identify the trachea.

**Trachea:** Tubelike "windpipe" running medially down the throat; part of the respiratory system.

Follow the trachea into the thoracic cavity; notice where it divides into two branches. These are the bronchi.

**Bronchi:** Two passageways that plunge laterally into the tissue of the two lungs.

To expose the esophagus, push the trachea to one side.

**Esophagus:** A food chute; the part of the digestive system that transports food from the pharynx (throat) to the stomach.

**Diaphragm:** A thin muscle attached to the inferior boundary of the rib cage; separates the thoracic and abdominal cavities.

Follow the esophagus through the diaphragm to its junction with the stomach.



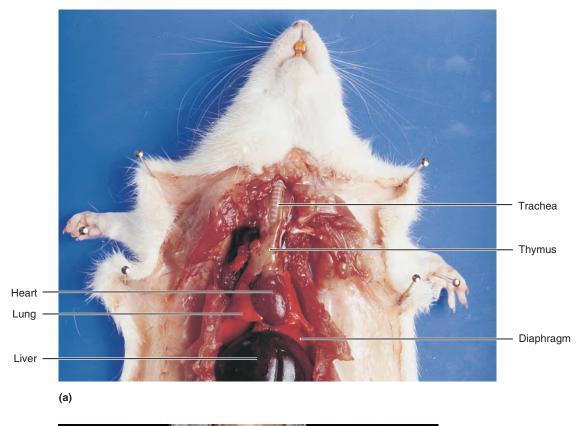

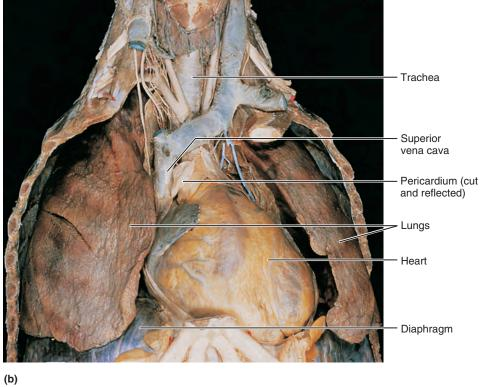

**Figure 2.3 Superficial organs of the thoracic cavity. (a)** Dissected rat. **(b)** Human cadaver.



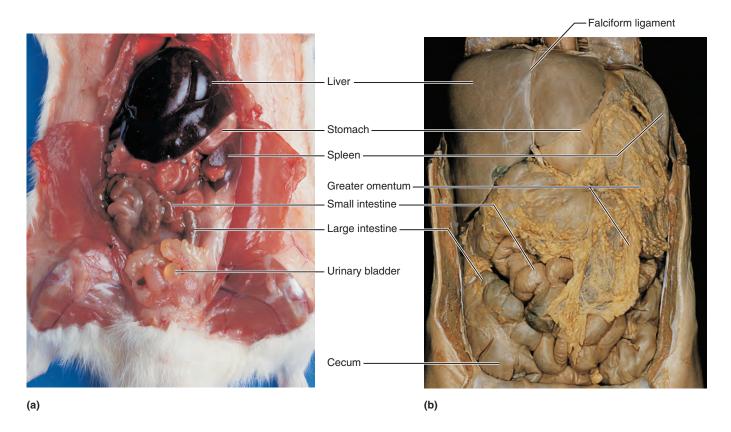

**Figure 2.4 Abdominal organs. (a)** Dissected rat, superficial view. **(b)** Human cadaver, superficial view.

**Stomach:** A curved organ important in food digestion and temporary food storage.

2. Examine the superficial structures of the abdomino-pelvic cavity. Lift the **greater omentum**, an extension of the peritoneum that covers the abdominal viscera. Continuing from the stomach, trace the rest of the digestive tract (Figure 2.4).

**Small intestine:** Connected to the stomach and ending just before the saclike cecum.

**Large intestine:** A large muscular tube connected to the small intestine and ending at the anus.

**Cecum:** The initial portion of the large intestine.

Follow the course of the large intestine to the rectum, which is partially covered by the urinary bladder.

**Rectum:** Terminal part of the large intestine; continuous with the anal canal (not visible in this dissection).

**Anus:** The opening of the digestive tract (through the anal canal) to the exterior.

Now lift the small intestine with the forceps to view the mesentery.

**Mesentery:** An apronlike serous membrane; suspends many of the digestive organs in the abdominal cavity. Notice that it is heavily invested with blood vessels and, more likely than not, riddled with large fat deposits.

Locate the remaining abdominal structures.

**Pancreas:** A diffuse gland; rests dorsal to and in the mesentery between the first portion of the small intestine and the stomach. You will need to lift the stomach to view the pancreas.

**Spleen:** A dark red organ curving around the left lateral side of the stomach; considered part of the lymphatic system and often called the red blood cell "graveyard."

**Liver:** Large and brownish red; the most superior organ in the abdominal cavity, directly beneath the diaphragm.

3. To locate the deeper structures of the abdominopelvic cavity, move the stomach and the intestines to one side with the probe.

Examine the posterior wall of the abdominal cavity to locate the two kidneys (Figure 2.5).

**Kidneys:** Bean-shaped organs; retroperitoneal (behind the peritoneum).

**Adrenal glands:** Large endocrine glands that sit on top of the superior margin of each kidney; considered part of the endocrine system.

Carefully strip away part of the peritoneum with forceps, and attempt to follow the course of one of the ureters to the bladder.

**Ureter:** Tube running from the indented region of a kidney to the urinary bladder.

**Urinary bladder:** The sac that serves as a reservoir for urine.







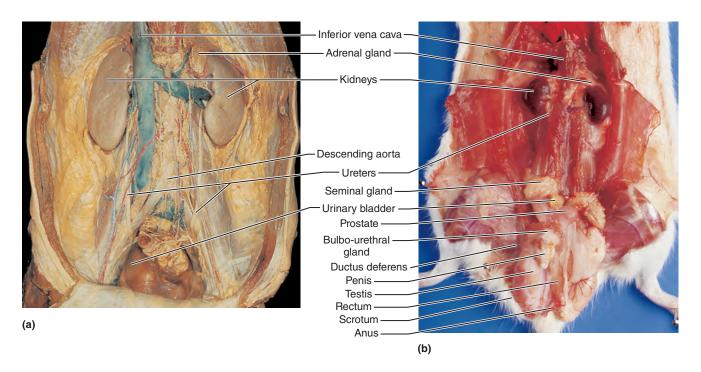

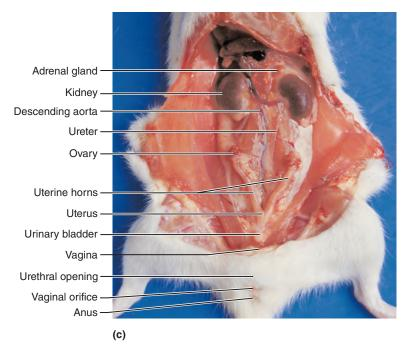

Figure 2.5 Deep structures of the abdominopelvic cavity. (a) Human cadaver. (b) Dissected male rat. (Some reproductive structures also shown.) (c) Dissected female rat. (Some reproductive structures also shown.)

4. In the midline of the body cavity lying between the kidneys are the two principal abdominal blood vessels. Identify each.

**Inferior vena cava:** The large vein that returns blood to the heart from the lower body regions.

**Descending aorta:** Deep to the inferior vena cava; the largest artery of the body; carries blood away from the heart down the midline of the body.

5. You will perform only a brief examination of reproductive organs. If you are working with a rat, first determine whether the animal is a male or female. Observe the ventral body surface beneath the tail. If a saclike scrotum and an opening for the anus are visible, the animal is a male. If three

body openings—urethral, vaginal, and anal—are present, it is a female.

#### Male Animal

Make a shallow incision into the **scrotum.** Loosen and lift out one oval **testis.** Exert a gentle pull on the testis to identify the slender **ductus deferens**, or **vas deferens**, which carries sperm from the testis superiorly into the abdominal cavity and joins with the urethra. The urethra runs through the penis of the male and carries both urine and sperm out of the body. Identify the **penis**, extending from the bladder to the ventral body wall. You may see other glands of the male rat's reproductive system (Figure 2.5b), but you don't need to identify them at this time.







#### Female Animal

Inspect the pelvic cavity to identify the Y-shaped **uterus** lying against the dorsal body wall and beneath the bladder (Figure 2.5c). Follow one of the uterine horns superiorly to identify an **ovary**, a small oval structure at the end of the uterine horn. (The rat uterus is quite different from the uterus of a human female, which is a single-chambered organ about the size and shape of a pear.) The inferior undivided part of the rat uterus is continuous with the **vagina**, which leads to the body exterior. Identify the **vaginal orifice** (external vaginal opening).

If you are working with a human cadaver, proceed as indicated next.

#### Male Cadaver

Make a shallow incision into the **scrotum (Figure 2.6a)**. Loosen and lift out the oval **testis**. Exert a gentle pull on the testis to identify the slender **ductus (vas) deferens**, which carries sperm from the testis superiorly into the abdominal

cavity (Figure 2.6b) and joins with the urethra. The urethra runs through the penis of the male and carries both urine and sperm out of the body. Identify the **penis**, extending from the bladder to the ventral body wall.

#### Female Cadaver

Inspect the pelvic cavity to identify the pear-shaped **uterus** lying against the dorsal body wall and superior to the bladder. Follow one of the **uterine tubes** superiorly to identify an **ovary**, a small oval structure at the end of the uterine tube (Figure 2.6c). The inferior part of the uterus is continuous with the **vagina**, which leads to the body exterior. Identify the **vaginal orifice** (external vaginal opening).

6. When you have finished your observations, rewrap or store the dissection animal or cadaver according to your instructor's directions. Wash the dissecting tools and equipment with laboratory detergent. Dispose of the gloves. Then wash and dry your hands before continuing with the examination of the human torso model.

**Figure 2.6** Human reproductive organs. (a) Male external genitalia. (b) Sagittal section of the male pelvis. (c) Sagittal section of the female pelvis.

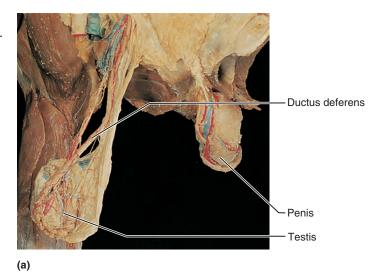

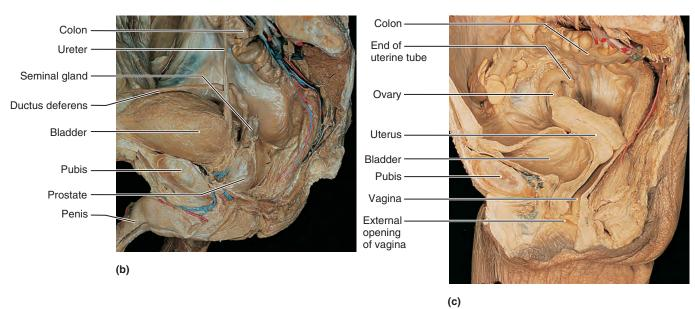







#### ACTIVITY 5

## **Examining the Human Torso Model**

- 1. Examine a human torso model to identify the organs listed next to the photograph of the human torso model (Figure 2.7). (If a torso model is not available, Figure 2.7 may be used for this part of the exercise). Some model organs will have to be removed to see the deeper organs.
- 2. Using the terms to the right of the figure (Figure 2.7), label each organ supplied with a leader line in the figure (Figure 2.7).
- 3. Place each of the organs listed in the correct body cavity or cavities. For organs found in the abdominopelvic cavity, also indicate which quadrant they occupy.

Dorsal body cavity
Thoracic cavity
•
Abdominopelvic cavity
-

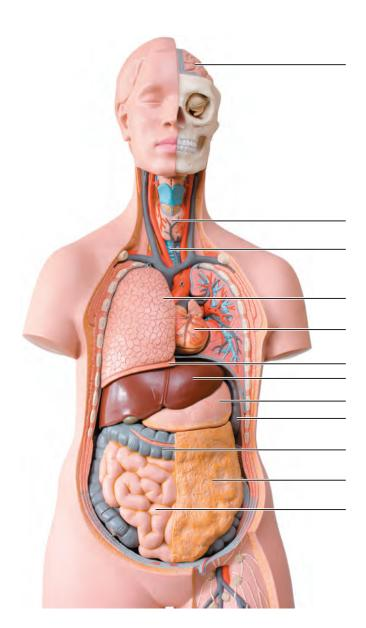

Figure 2.7 Human torso model.

Adrenal gland

Aortic arch

Brain

Bronchi

Descending aorta

Diaphragm

Esophagus

Greater omentum

Heart

Inferior vena cava

Kidneys

Large intestine

Liver

Lungs

Pancreas

Rectum

Small intestine

Spinal cord

Spleen

Stomach

Thyroid gland

Trachea

Ureters

Urinary bladder

12/4/12 11:36 AM







#### 24 Exercise 2

4. Determine which organs are found in each abdominopel-vic region, and record below.	Urinary:
Umbilical region:	Cardiovascular:
Epigastric region:	Cardiovascular.
Hypogastric region:	E. L. day
Right iliac region:	Endocrine:
Left iliac region:	Denne de etimo
Right lumbar region:	Reproductive:
Left lumbar region:	Respiratory:
Right hypochondriac region:	
Left hypochondriac region:	Lymphatic/immune:
Now, assign each of the organs just identified to one of the organ system categories listed below.	Lymphade/mmdie.
Digestive:	Nervous:

#### GROUP CHALLENGE

## **Odd Organ Out**

Each box below contains four organs. One of the listed organs in each case does *not* share a characteristic that the other three do. Circle the organ that doesn't belong with the others, and explain why it is singled out. What characteristic is it missing? Sometimes there may be multiple

reasons why the organ doesn't belong with the others. Include as many as you can think of, but make sure the organ does not have the key characteristic(s). Use the table (Table 2.1) and the pictures in your lab manual to help you select and justify your answer.

1. Which is the "odd organ"?	Why is it the odd one out?
Stomach Teeth Small intestine Oral cavity	
2. Which is the "odd organ"?	Why is it the odd one out?
Thyroid gland Thymus Spleen Lymph nodes	
3. Which is the "odd organ"?	Why is it the odd one out?
Ovaries Prostate gland Uterus Uterine tubes	
4. Which is the "odd organ"?	Why is it the odd one out?
Stomach Small intestine Esophagus Large intestine	

	ı	ĺ
	ı	
′	ì	)
		)

Name		 	
Lab Tir	ne/Date		

# **Organ Systems Overview**

1.					organ s	ystems (in the key) th	at are pre	sent in all subd	ivisions o	f the	
	Key:		cardiovascula digestive endocrine		d. e. f.	integumentary lymphatic/immune muscular	g. h. i.	nervous reproductive respiratory	j. k.	ske urii	letal nary
				. 1.		e body of nitrogen-co					
				2.	is affe	cted by removal of the	e thyroid	gland			
				3.	provid	les support and levers	on which	the muscular s	ystem act	ts	
				4.	includ	es the heart					
				5.	protec	ts underlying organs i	from dryi	ng out and from	n mechani	ical d	lamage
				6.	protec	ts the body; destroys	bacteria a	and tumor cells			
				7.	breaks	down ingested food	into its bu	uilding blocks			
				8.	remov	es carbon dioxide fro	m the blo	ood			
				9.	delive	rs oxygen and nutrien	ts to the t	issues			
				10.	moves	the limbs; facilitates	facial ex	pression			
				11.	conser	ves body water or eli	minates e	excesses			
				and		12.	facilitate	conception and	childbea	ring	
				13.	control	s the body by means	of chemic	cal molecules ca	alled horn	none	S
				14.	is dama	aged when you cut yo	ur finger	or get a severe	sunburn		
2.	Using	g the	key above, ch	100S€	e the or	gan system to which e	each of th	e following sets	of organ	s or l	body structures belongs.
						ymus, spleen, mphatic vessels				5.	epidermis, dermis, cutaneous sense organs
						ones, cartilages, ndons				6.	testis, ductus deferens, urethra
						ancreas, pituitary, Irenal glands	_			<sub>-</sub> 7.	esophagus, large intestine, rectum
					4. tra	achea, bronchi,				8.	muscles of the thigh,

MARI4183\_07\_C02\_pp015-026.indd 25

lungs

16/11/12 10:48 AM

postural muscles

**Final Pages** 



#### 26 **Review Sheet 2**

3.	Using the	e key below,	place the	following	gorgans	in their p	roper bod	y cavity. I	Letters may	be used mor	e than once.	
	Kev: a.	abdominor	pelvic	b. (	eranial	C.	spinal	d.	thoracic			

 1.	stomach	 4.	liver	 7.	heart
 2.	esophagus	 5.	spinal cord	 8.	trache

**4.** Using the organs listed in question 3 above, record, by number, which would be found in the abdominal regions listed below.

\_\_\_\_\_\_ 6. urinary bladder

 1.	hypogastric region	 4.	epigastric region
 2.	right lumbar region	 5.	left iliac region
 3.	umbilical region	 6.	left hypochondriac region

5. The levels of organization of a living body are as follows: chemicals, \_\_\_\_

**6.** Define *organ*.

\_\_\_\_\_, and organism.

7. Using the terms provided, correctly identify all of the body organs indicated with leader lines in the drawings below. Then name the organ systems by entering the name of each on the answer blank below each drawing.

Key: blood vessels brain

heart kidney

\_\_\_\_\_ 3. large intestine

nerves sensory receptor

ureter

spinal cord

urethra

urinary bladder

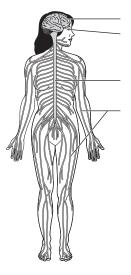

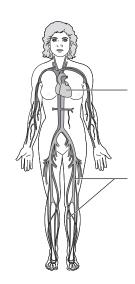

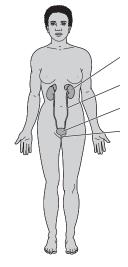

9. rectum

b.

**8.** Why is it helpful to study the external and internal structures of the rat? \_\_\_\_